



this boy 5years had vesicles on the palms with erythema around the lesions. Lesions affect predominantly the palms. He has dysphagia and 2 aphthous-like lesion on the tongue.

What is it?- 1 point

A 22 year old man presents to the A&E department complaining of left testicular pain. He is mildly tachycardic and pyrexial at 38.5°C. Yesterday he was started by his GP on antibiotics for a tooth abscess and was planning to see a dentist today but for the testicular pain and swelling.

He denies any unprotected intercourse with strangers and is married, his wife is 20 and 2 months pregnant.

What is the most likely diagnosis? 2 points

How would you treat him?- 2 points

What other important advice would you give him and why?- 2 points



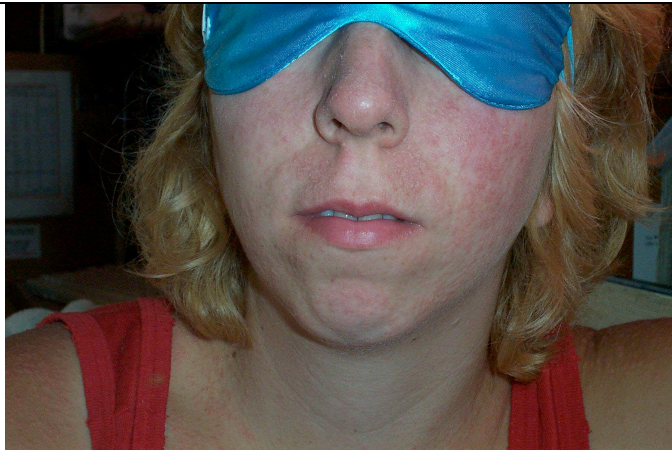

This 22 year old primary school teacher developed a diffuse symmetric red papular eruption all over her body.

What is it? 1 point

What else is this patient likely to complain of and how would you treat those complaints? 2 points