

A 28 year old man is brought in from an RTA. His car rolled over an embankment and hit a tree with the driver side door. No one else was involved. The accident happened 6 hours ago in the middle of the night and the pt was unable to get out on his own. He has obvious deformity to his mid thigh, ABCs are stable and does not appear to have any other injuries. His Pulse is 130, BP 110/90, cap refill is up to 3 secs.



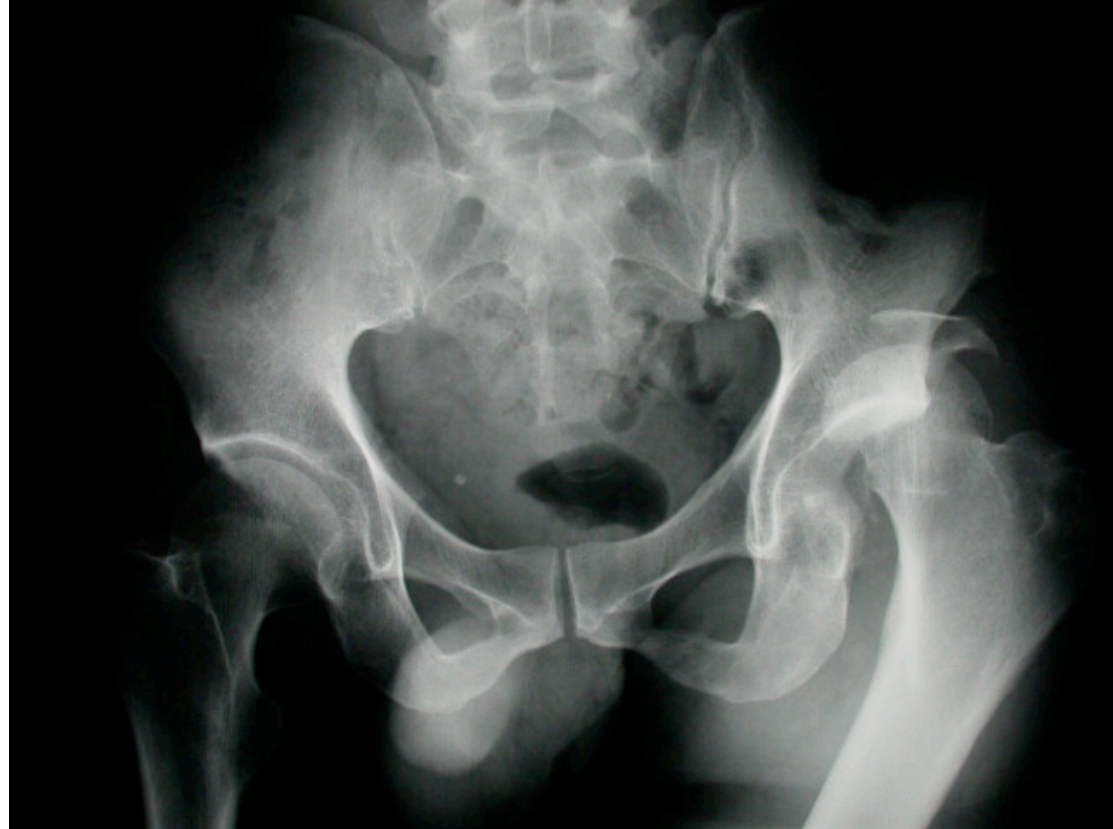

His CXr and C spine are clear, what does the hip X-ray show? 1 point  
What 3 nerves are likely to be damaged with this injury and how could you test for it in A&E? 3 points

Name 5 other injuries and nerves which are associated these injuries. 5 points

The pt is suddenly becoming more SOB and confused. You notice a few purple spots on his face and upper trunk similar to the one on the lip here



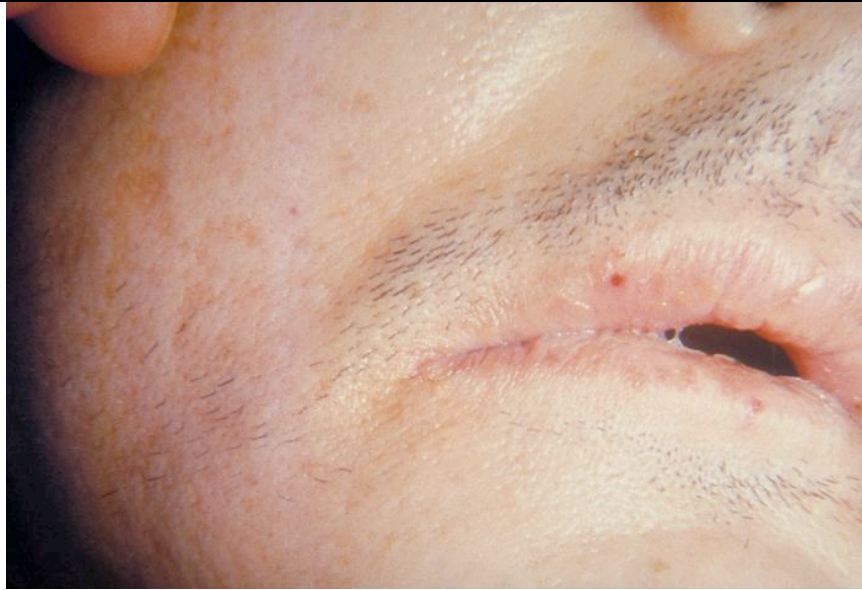

What is the likely cause for his sudden deterioration? 1 point