

A 25 year old man is brought in by his friend. He had come off his motorcycle the previous night. He slid off at about 50-60mph and hit a kerb with his L shoulder. His shoulder has been very painful since and today, when he sobered up, he noticed that he is having problems holding anything with his hand which also feels numb.

What is the most likely injury he sustained? 1 point

List 2 signs of this injury which might be obvious on simple observation. 2 points

He does not feel SOB and his pulse is 75 regular. He does not appear to have any other injuries. What would be your initial management of this patient? 1 point

On examination you find that he has reduced sensation over the area on right. Which 3 dermatomes are likely to be affected? 1 points
Which movements are likely to be affected by this injury? 3 points



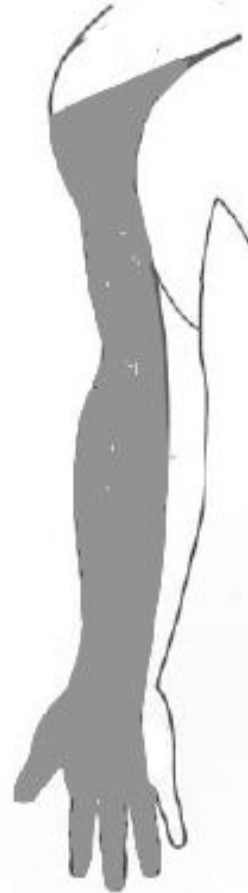

List 3 other bony injuries likely in this patient? 3