



What is the diagnosis and what is the most common cause 1 point

What is the most common disease predisposing to this condition and give a differential diagnosis of this X-ray. 1 point

Describe your immediate management of this patient. 3 points



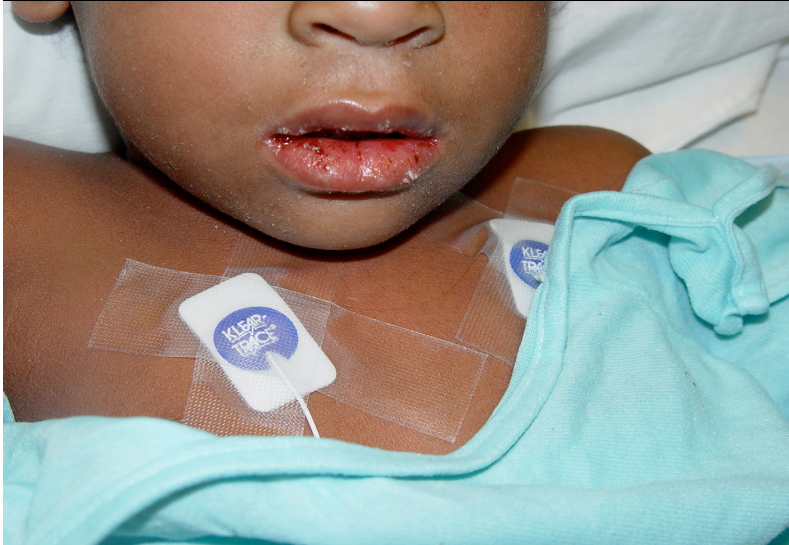

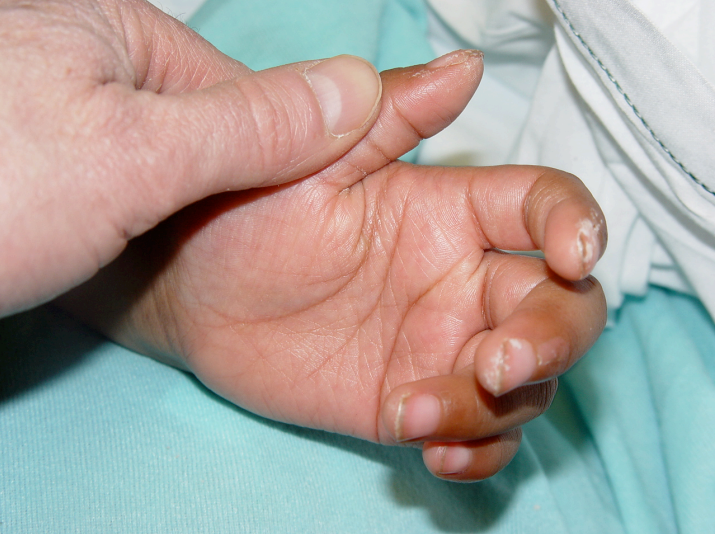

This, normally healthy, 4 year old child presented with a 6 day H/O temperature up to 40, also has red eyes. Has not been eating well and is crying on passing water. What is the most likely diagnosis, what treatment can be given in A&E, and what investigation should be done within 24 hours? 3 points

What is the treatment of choice for this condition and what is the most serious long term complication? 2 points